

Children 5-12 Years Old Who Were Injured or Permanently Disabled by Pfizer or Moderna COVID-19 mRNA Vaccines. 25 Horror Stories Every Parent Should Have in Their Legal Files

By Dr. William Makis

Global Research, May 05, 2023

COVID Intel

All Global Research articles can be read in 51 languages by activating the Translate Website button below the author's name.

Theme: Science and Medicine

To receive Global Research's Daily Newsletter (selected articles), click here.

Click the share button above to email/forward this article to your friends and colleagues. Follow us on <u>Instagram</u> and <u>Twitter</u> and subscribe to our <u>Telegram Channel</u>. Feel free to repost and share widely Global Research articles.

Fishers, IN - 10 year old girl Arianna developed CRPS (Complex Regional Pain Syndrome) within 24 hours of COVID-19 booster shot in Jan. 2023 (click here)

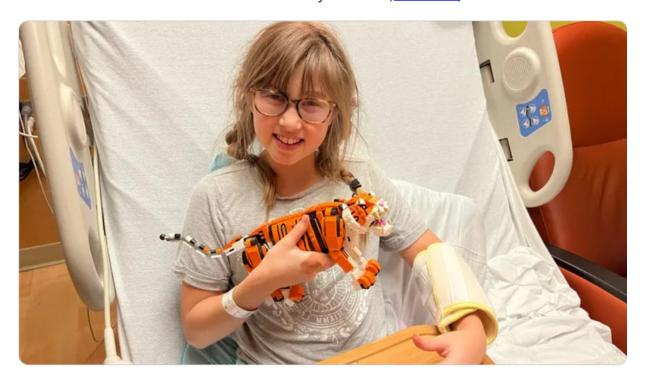

Hong Kong – 11 year old girl Siu Yik-Tung developed myocarditis 3 weeks after 2nd Pfizer mRNA jab, spent a month in Children's Hospital Intensive Care Unit, July 2022 (<u>click here</u>)(<u>click here</u>)



Her aunt said that Siu's organs have recovered and are functioning again, but the nerves for her legs will take more time to recover and she will be wheelchair-bound until her muscles gain strength again.

Thailand – 7 year old girl Pimpakarn Khotphakdi developed dark purple spots on her skin and began oozing blood from her eyes and skin 2 weeks after Pfizer COVID-19 mRNA vaccine, April 2022 (click here)

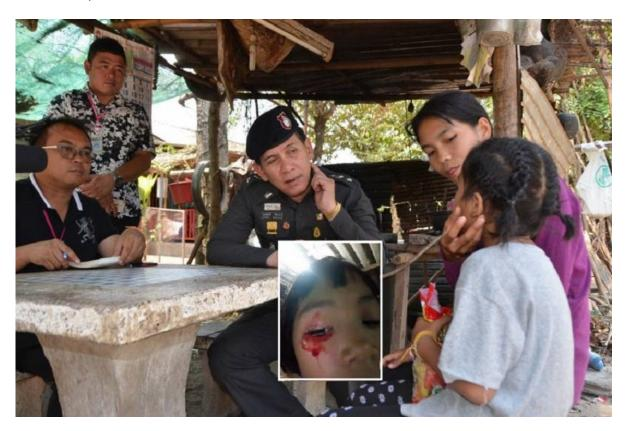

Bongara, Peru – 8 year old boy Richard Jeferson Bustamante Bautista got Stevens-Johnson Syndrome after 2nd Pfizer mRNA dose on Feb. 21, 2022 (click here)

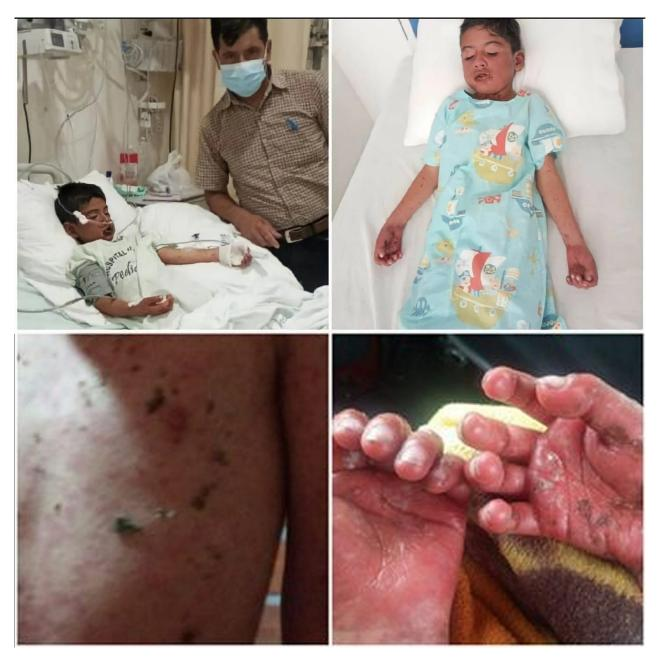

Sao Paolo, Brazil – 10 year old Luisa Petenuci suffered cardiac arrest 12 hours after her 1st Pfizer COVID-19 mRNA vaccine on Jan. 18, 2022 (<u>click here</u>)

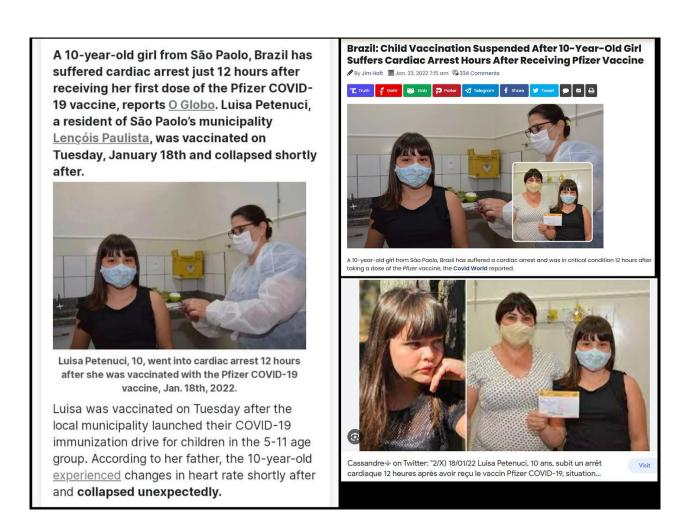

Minnesota – 6 year old boy Milo Edberg developed myocarditis after Pfizer COVID-19 vaccine on Dec. 10, 2021. He remained intubated for a month and a half (<u>click here</u>)

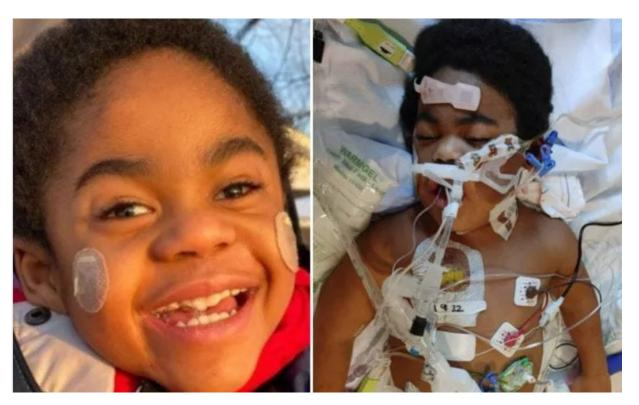

Pennsylvania – 8 year old Harper Gewin had a stroke and brain hemorrhaging 7 days following Pfizer mRNA jab (Nov. 2021) (<u>click here</u>)

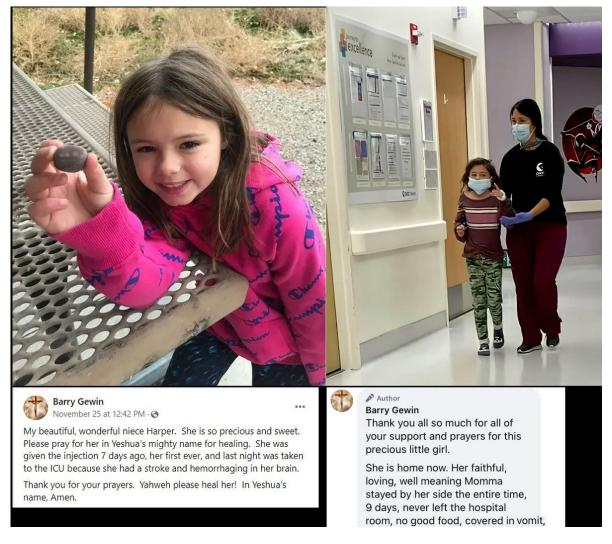

Publications

Thailand – 12 year old girl developed "Toxic epidermal necrolysis" after 1st dose of Pfizer COVID-19 mRNA jab, published November 2021 ($\underline{\text{click here}}$)

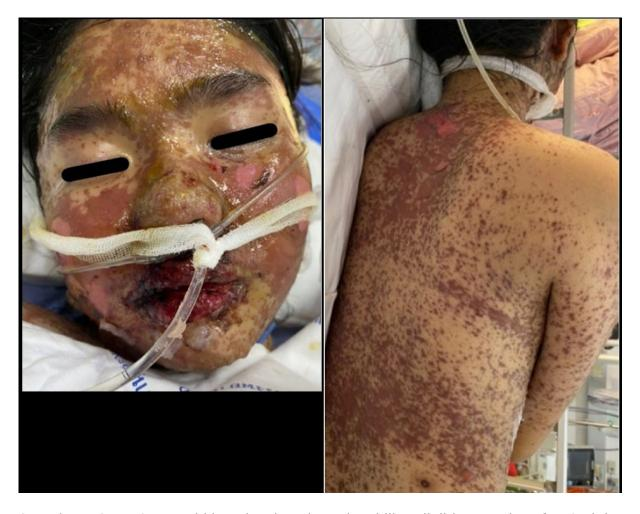

San Diego, CA – 12 year old boy developed "Eosinophilic cellulitis" one day after 2nd dose of Pfizer COVID-19 mRNA jab, Jan. 2022 ($\underline{\text{click here}}$)

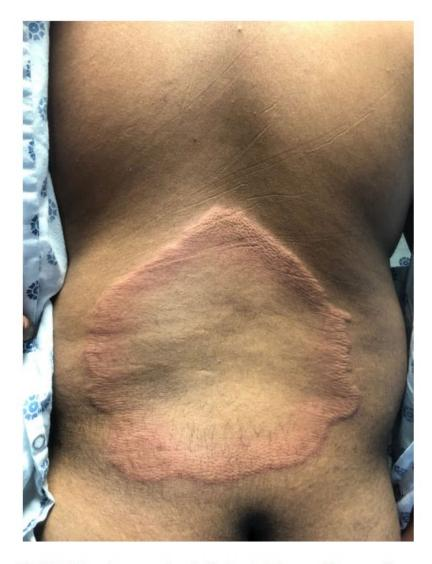

FIGURE 1 Large annular pink indurated plaque with a peau d' orange appearance on lower back

Florida – 10 year old girl developed Acute disseminated encephalomyelitis with autoimmune brain lesions after 2nd Pfizer COVID-19 mRNA jab, July 2022 (click here)

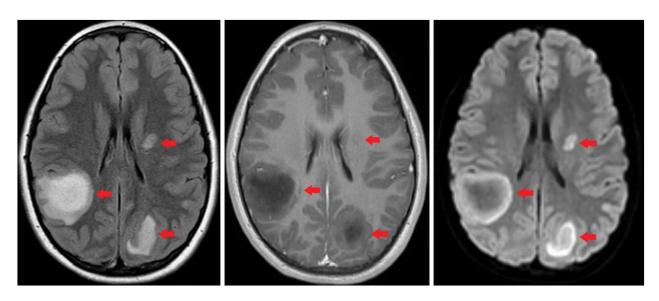

China – 11 year old girl developed MIS-C after inactivated COVID-19 vaccine, Feb. 2023 (click here)

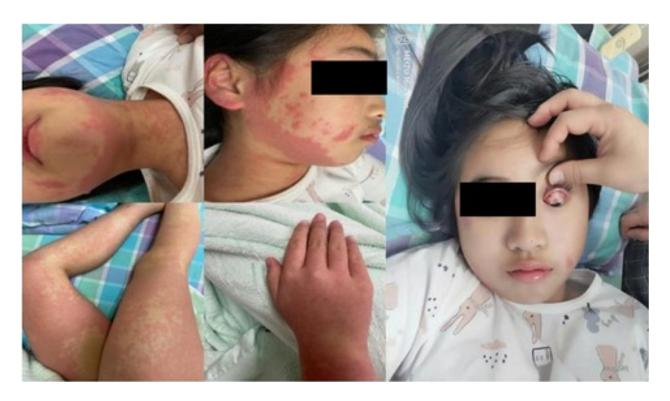

Saudi Arabia – 12 year old boy developed multisystem inflammatory syndrome (MIS-C) following 2 doses of Moderna mRNA vaccine, March 2022 (click here)

South Korea – 12 year old boy developed acute kidney injury after 2nd dose of Pfizer COVID-19 mRNA vaccine, Jan. 2022 (click here)

<u>VAERS ID: 2187799</u> – 10 yo boy (New Jersey) (March 2022)

44 days after 1st dose of Pfizer, he starts having what has become an almost daily "episode" that would be described as a panic attack with hallucinations. He becomes very disoriented, stating that images appear and words sound very fast to him. After episode is over, he is able to articulate what he experienced. This is completely out of character for him, he is very social, good student and athlete.

<u>VAERS ID: 2163473</u> – 8 yo girl (Virginia) (Feb 2022)

40 days after 1st Pfizer dose, girl changed mentally. Appears to have seizure but it's not a seizure. She cannot respond during these episodes and began to see and hear things that aren't there. Happens over and over, has 5 emergency visits.

A month later she is still undiagnosed and having memory loss, regression, delirium in waves. Unaware of age, year of birth, season, counting 1 to 10. Before 1st Pfizer dose, she had no neurological troubles, she was a straight A student who was bright and happy. She has lost memory and regressed. Woke up a different person who became unable to be touched or consoled. Permanently disabled.

<u>VAERS ID: 2018697</u> – 9 yo boy (New Jersey) (Dec 2021)

One day after 1st Pfizer dose, he had a severe headache for 2 days. Could barely speak, not really talking and not really responding. Had hallucinations and Alice in Wonderland Syndrome. Everything looked small. Has not recovered.

VAERS ID: 2014388 - 8 year old girl (Illinois) developed vaginal bleeding 9 days after Pfizer

on Dec. 12, 2021

<u>VAERS ID: 2002198</u> – 11 year old boy (California) – developed persistent tremors in arms and legs after 1st Pfizer mRNA jab (Dec. 2021)

<u>VAERS ID: 1976737</u> – 5 year old girl (Tennessee) 24 hr after 1st Pfizer mRNA jab developed seizures, behavior changes, motor tics (Dec. 2021)

<u>Australia TGA 698578</u> – 8 year old girl had pericarditis after Pfizer mRNA jab (Jan. 21, 2022)

<u>Australia TGA 697752</u> – 10 year old boy had myocarditis and pericarditis after Pfizer mRNA jab (Jan. 20, 2022)

<u>Australia TGA 697518</u> – 8 year old boy suffered swelling to: scrotum, face, lips, eyes, rash, chest pain (Jan. 20, 2022)

<u>Australia TGA 755787</u> – 6 year old girl developed Pericarditis after Moderna vaccine (Oct. 21, 2022)

<u>Australia TGA 767774</u> – 5 year old girl developed vaginal hemorrhage after Pfizer vaccine (Feb. 28, 2023)

My Take...

I hit the substack limit on how much I can fit into one article.

Every parent should have this information in their legal files.

These are COVID-19 vaccine side effects in children that should never have been given these toxic pharmaceutical products.

Not safe or effective.

*

Note to readers: Please click the share button above. Follow us on Instagram and Twitter and subscribe to our Telegram Channel. Feel free to repost and share widely Global Research articles.

Dr. William Makis is a Canadian physician with expertise in Radiology, Oncology and Immunology. Governor General's Medal, University of Toronto Scholar. Author of 100+ peer-reviewed medical publications.

Featured image is from The Vaccine Reaction



The Worldwide Corona Crisis, Global Coup d'Etat Against

Humanity

by Michel Chossudovsky

Michel Chossudovsky reviews in detail how this insidious project "destroys people's lives". He provides a comprehensive analysis of everything you need to know about the "pandemic" — from the medical dimensions to the economic and social repercussions, political underpinnings, and mental and psychological impacts.

"My objective as an author is to inform people worldwide and refute the official narrative which has been used as a justification to destabilize the economic and social fabric of entire countries, followed by the imposition of the "deadly" COVID-19 "vaccine". This crisis affects humanity in its entirety: almost 8 billion people. We stand in solidarity with our fellow human beings and our children worldwide. Truth is a powerful instrument."

ISBN: 978-0-9879389-3-0, Year: 2022, PDF Ebook, Pages: 164, 15 Chapters

Price: \$11.50 Get yours for FREE! Click here to download.

We encourage you to support the eBook project by making a donation through Global Research's <u>DonorBox "Worldwide Corona Crisis" Campaign Page</u>.

The original source of this article is <u>COVID Intel</u> Copyright © <u>Dr. William Makis</u>, <u>COVID Intel</u>, 2023

Comment on Global Research Articles on our Facebook page

Become a Member of Global Research

Articles by: Dr. William Makis

Disclaimer: The contents of this article are of sole responsibility of the author(s). The Centre for Research on Globalization will not be responsible for any inaccurate or incorrect statement in this article. The Centre of Research on Globalization grants permission to cross-post Global Research articles on community internet sites as long the source and copyright are acknowledged together with a hyperlink to the original Global Research article. For publication of Global Research articles in print or other forms including commercial internet sites, contact: publications@globalresearch.ca

www.globalresearch.ca contains copyrighted material the use of which has not always been specifically authorized by the copyright owner. We are making such material available to our readers under the provisions of "fair use" in an effort to advance a better understanding of political, economic and social issues. The material on this site is distributed without profit to those who have expressed a prior interest in receiving it for research and educational purposes. If you wish to use copyrighted material for purposes other than "fair use" you must request permission from the copyright owner.

For media inquiries: publications@globalresearch.ca